CASE REPORT



Archives of Clinical Dermatology

Alopecia Areata and Severe Psoriasis Successfully Treated with Apremilast

Sheila Requena López, MD*; Celia Gómez de Castro, MD; Pablo Munguía Calzada, MD; Pablo Coto Segura, MD

Department of Dermatology, Central University Hospital of Asturias, Oviedo, Spain

Abstract

Alopecia areata is a T-cell mediated autoimmune disease of nonscarring hair loss with no effective treatment that induces and sustains remission. Apremilast, a small molecule inhibitor of PDE4 approved for the treatment of psoriasis and psoriatic arthritis, showed rapid and extensive scalphair regrowth in a patient who had psoriasis and ophiasic alopecia areata.

Introduction

The association between alopecia areata (AA) and psoriasis is a well-known but rare condition [1]. AA management in daily clinical practice remains unsatisfactory.

We report herein, for the first time, a patient who had remarkably extensive scalp-hair growth while she had been receiving Apremilast for psoriasis localized in the scalp and body.

Case Report

A 57-year-old woman with a seven-year history of psoriasis and psoriatic arthritis was referred to our department, because at the time of psoriasis, she had also developed ophiasic alopecia areata. Psoriasis was treated with topical steroids, vitamin D analogues, UVB narrow band, and methotrexate, but they were ineffective. Treatment for alopecia areata included topical clobetasol propionate and minoxidil 5%, but there was no remarkable hair growth.

Dermatological examination revealed typical psoriasis plaques in both alopecic and non-alopecic areas of the scalp, arms, and trunk with initial Psoriasis Area and Severity Index (PASI) of 12, Body Surface Area (BSA) of 16, Physician's Global Assessment (PGA) of 3, and Scalp PGA of 4. It was remarkable that the patient complained of very severe itching (Itch Numeric Rating Scale of 8) and extensive hair loss of the temporal, parietal, and occipital regions of the scalp (Fig. 1).

There was no family history of AA or psoriasis. Rheumatologist consultation and radiography confirmed the diagnosis of psoriatic arthritis. Laboratory findings showed no abnormalities.

*Correspondence: Sheila Requena López, MD

Department of Dermatology, Central University Hospital of Asturias, Oviedo, Spain. E-mail: sheilarequenalopez@gmail.com

Received: July 7, 2017; **Accepted:** August 28, 2017; **Published:** September 27, 2017 Archives of Clinical Dermatology. 2017;1(1):2

DOI: 10.24983/scitemed.acd.2017.00033

Copyright © 2017 The Author(s). This is an open-access article distributed under the terms of the Creative Commons Attribution 4.0 International License (CC-BY).

Treatment with Apremilast was started as label dosing, and after 6 weeks the patient showed significant improvement in psoriasis lesions with reduced erythema and scaling, and marked improvement of pruritus. Interestingly, significant hair regrowth was seen on the scalp (Fig. 2), and with the on-going Apremilast therapy, hair continued to grow until it achieved complete regrowth.

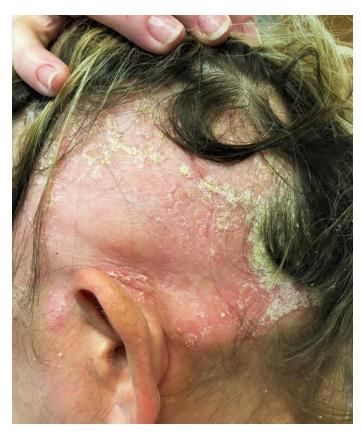

Figure 1. Ophiasic alopecia areata before treatment with Apremilast.

Case Report

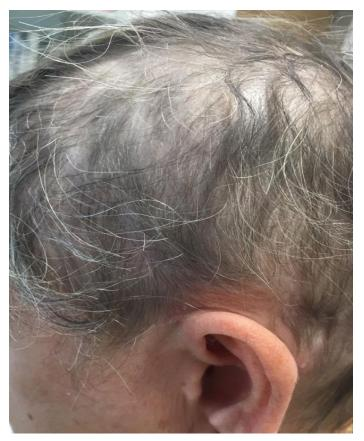

Figure 2. Significant scalp-hair regrowth after 6 weeks with Apremilast.

The patient developed diarrhea attributed to Apremilast since the first week, and subsequently weight loss (seven kilograms in 8 weeks). As the patient declined to stop the treatment, the drug use was continued, associating it with an oral antidiarrheal agent as loperamide and probiotics

After twelve weeks, there was a successful hair regrowth on the scalp, in particular, in the areas with psoriasis lesions. The patient`s scalp hair was approximately 5 cm long with no remaining patches of AA (Fig. 3). Alopecia areata and psoriasis scalp were completely resolved. As the gastrointestinal side effects remained despite the complementary treatment, the patient agreed to stop the treatment. Six months later, the patient is still asymptomatic.

Discussion

While many factors have been implicated in the pathogenesis of AA, it is now clear that the immune system is the major player, with T cells and a collapse of the physiological immune privilege of the hair follicle playing critical roles [2]. Although the Th1 pathway has been suggested as pivotal in the disease, recent studies suggest that Th2, Th9, phosphodiesterase (PDE) 4, and IL-23 axes might contribute to AA pathogenesis [3]. Animal models have greatly helped to elucidate critical cellular and molecular immune pathways in AA. Instead, a humanized mouse model of AA has been used to demonstrate the previously hypothesized key role of CD8+ T cells and NKG2D+ cells in AA pathogenesis [4].

PDE4 inhibitors (Apremilast) showed very recently the efficacy in treating AA in a humanized AA mouse model that employs normal human scalp skin and PBMCs from healthy donors that are transplanted onto SCID/Beige mice [5]. In that paper, the group of mice treated with Apremilast showed almost complete absence of CD8+, NKG2D+ cells and reduced production of pro-inflammatory cytokines, such as IFN-gamma and TNF-alpha. PDE4 was also highly increased in human AA lesions.

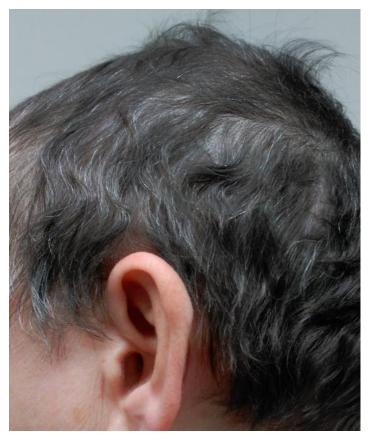

Figure 3. Total scalp-hair regrowth with a cosmetically important response after 12 weeks with Apremilast.

Psoriatic alopecia is difficult to distinguish from AA [6]. The frequency of AA, the ophiasic pattern of the alopecia in our patient, and the presence of yellow dots in the dermoscopy led us to consider the diagnosis of AA as more probable. The gastrointestinal side effects were also remarkable in our patient. Although the weight loss was thought to be independent of diarrhea, and usually it was found to be 1.5 kg on average over a one-year period, we thought this was not the case in our patient, and we finally decided to stop the treatment [7, 8].

Conclusion

In this case report, it was interesting to observe the amazing effectiveness of Apremilast in refractory ophiasis AA with a rapid and highly scalp-hair regrowth with a cosmetically important response.

Abbreviations

AA, alopecia areata; PASI, Psoriasis Area and Severity Index; BSA, Body Surface Area; PGA, Physician's Global Assessment; PDE, phosphodiester.

Keywords

Alopecia areata; psoriasis; phosphodiesterase 4 inhibitors.

Article Information

Conflict of Interest Disclosures: None **Funding:** None

References

- 1. Khaled A, Hawilo A, Zaouak A et al. Association between scalp psoriasis and alopecia areata. Tunis Med 2012;90:344.
- Dainichi T and Kabashima K. Alopecia areata: What's new in epidemiology, pathogenesis, diagnosis, and therapeutic options? Journal of Dermatological Science 2017;86:3-12.

Case Report

- Renert-Yual Y and Guttman-Yassky E. A novel therapeutic paradigm for patients with extensive alopecia areata. Expert Opinion on Biological Therapy 2016;16:1005-1014.
- Gilhar A, Schrum AG, Etzioni A, Waldmann H and Paus R. Alopecia areata: Animal models illuminate autoimmune pathogenesis and novel immunotherapeutic strategies. Autoimmunity Review 2016;15:726-735.
- 5. Keren A, Shemer A, Ullmann Y, et al. The PDE4 inhibitor, apremilast, suppresses experimentally induced alopecia areata in human skin in vivo. Journal of Dermatological Science 2015;77:74–76.
- 6. George SM, Taylor MR and Farrant PB. Psoriatic alopecia. Clinical and

- Experimental Dermatology 2015;40:717-721.
- Reich K, Gooderham M, Green L et al. The efficacy and safety of apremilast, etanercept and placebo in patients with moderate-to-severe plaque psoriasis: 52-week results from a phase IIIb, randomized, placebo-controlled trial (LIBERATE). Journal of the European Academy of Dermatology and Venereology 2017;31:507-517.
- Crowley J, Thaçi D, Joly P et al. Long-term safety and tolerability of apremilast in patients with psoriasis: Pooled safety analysis for ≥156 weeks from 2 phase 3, randomized, controlled trials (ESTEEM 1 and 2). Journal of the American Academy of Dermatology 2017;77:310-317