# **Archives of Otorhinolaryngology-Head & Neck Surgery**

### **CASE REPORT**

# Need for Re-classifying the Rare Condition of Ectopic Hamartomatous Thymoma Based on Tumor Analysis

Monalisa Hui, MD¹; Shantveer G Uppin, MD¹\*; Tara Roshni Paul, MD¹; Subhranshu Jena, MS²; Rajashekar Santappa Patil, MS, DNB²; R Ranganath, MCh²





#### **ABSTRACT**

Ectopic hamartomatous thymoma is a rare tumor with uncertain histogenesis. In this paper, we present a rare case with a description of its histopathological and immunohistochemical features, along with its possible histogenesis. The case is about a 60-year-old male patient who had been suffering from swelling of the neck for 10 years. Clinical and imaging findings were suggestive of lipoma. When examined under a microscope, the tumor was found to be composed of mature adipose tissue, spindle cells and epithelial islands. The epithelial component was arranged in solid nests and tiny cystic spaces lined by cuboidal cells. There were fascicles of plump spindle cells with intervening delicate spindle cells. On conducting immunohistochemistry, it was observed that Pan CK was positive in the epithelial and plump spindle cells. The cell nests were positive for p40 and negative for PAX 8. The periphery of the cell nests and spindle cells were positive for myoepithelial markers SMA, CD10, calponin, and D2-40. Cells lining the cystic spaces at the center of the cell nests were positive for CEA. The plump spindle cells were negative for CD34. On follow up examination, it was found that there was no evidence of recurrence or metastasis after 6 months of resection. In conclusion, morphological and immunohistochemical findings do not suggest a thymic origin but point to the possibility of a tumor arising from branchial remnants. The plump spindle cells were found to be myoepithelial in nature and had phenotypic and histogenetic similarity to the peripheral layer of epithelial cell nests. Hence, we suggest that the existing term of ectopic hamartomatous thymoma is inappropriate and be replaced with a suitable nomenclature that aptly denotes its phenotype comprising epithelial, myoepithelial and mesenchymal components. We also favor re-designating and re-classifying this entity.

## **INTRODUCTION**

Ectopic hamartomatous thymoma is a rare tumor occurring in the lower part of the neck. It is a benign tumor consisting of variable admixture of adipose tissue, spindle cells and epithelial islands. Till 2018, a total number of 80 cases have been reported in literature [1,2]. In this paper, we report one such case in which a subcutaneous suprasternal mass clinically and radiologically mimicking lipoma was observed. We describe in detail its histopathological and immunohistochemical features, its possible histogenesis, and a review of relevant literature. The paper also emphasizes the need for re-designating and re-classifying this type of tumor.

#### **CASE REPORT**

This paper describes the case of a 60-year-old male patient suffering from swelling of the neck for 10 years. The swelling was gradually increasing in size and was observed to be non-tender. It did not move with deglutition or protrusion of tongue. There was no history of loss of weight or appetite. The patient did not have a family history of such a tumor. On examination, it was observed that there was a subcutaneous mass in the suprasternal notch, of soft consistency. Pallor, icterus, lymphadenopathy or organomegaly were not found. Laboratory parameters revealed a normal hemogram. Chest X ray and echocardiography did not reveal any abnormality. High-resolution real-time ultrasound of the neck showed a large well-defined heterogeneous mass primarily hyper echoic in the left paramedian supra sternal area, with cystic septations. There was no evidence of calcification or internal vascularity. It was observed that the mass was separate from the thyroid gland. The thyroid was unremarkable. No enlarged lymph nodes were seen. Contrast enhanced com-

puted tomography of the neck and upper part of the chest showed a well-defined dense space of soft tissue occupying lesion in the anterior aspect of the neck in left paramedian location measuring  $6.4\times5.3$  cm. There was no evidence of calcification. The lesion was located in the subcutaneous plane with splaying and compression of the left sternocleidomastoid muscle anteriorly towards the left lobe of thyroid suggesting the possibility of lipoma/dermoid cyst (Figure 1). Fine needle aspiration cytology suggested the presence of a skin adnexal tumor.

In addition, the patient had an expansile lucent contrast enhancing lesion with thick sclerotic rim in the greater wing of sphenoid extending to pterygoid plate pressing the sphenoid sinus, which suggested the presence of fibrous dysplasia. The suprasternal mass was excised with a clinical suspicion of lipoma and sent for histopathological examination.

The mass was well circumscribed and had a smooth surface. The cut section of the mass was entirely solid, yellow to gray white in color. During microscopic examination, it was seen that the tumor was composed of mature adipose tissue, spindle cells, and epithelial component in varying proportions (Figure 2). The epithelial component was observed as consisting of stratified squamous epithelium arranged in anastomosing cords, solid nests, and islands. Some of the cell nests showed central cystic spaces lined by squamous or cuboidal epithelial cells. In addition, large cystic spaces lined by glandular epithelial cells were also observed. In some epithelial islands the centrally located cells showed increased keratinization and squamous pearl formation. In some foci the epithelial cells showed cytoplasmic clearing. The predominantly present plump spindle cells were arranged in fascicles and lattice-like network. These cells had oval to elongated nuclei with finely dispersed chromatin with an indistinct eosinophilic cytoplasm. At several locations the plump spindles appeared to merge with the peripheral cells of epithelial nests/islands. The areas between the plump spindle cells surrounding the epithelial islands and mature adipose tissue showed delicate fibroblast-like spindle cells mixed with

IHC Markers	Epithelial Cells	Plump spindle cells	Delicate spindle (Fibroblastic) cells	Adipose tissue	Lymphoid cells
Pan CK	Positive	Positive	Negative	Negative	Negative
EMA	Epithelial cell nests/islands, sparing the peripheral layer of cells	Negative	Negative	Negative	Negative
mCEA	Cuboidal cells lining the cysts as well as central cystic spaces within the epithelial nests/islands	Negative	Negative	Negative	Negative
PAX8	Negative	Negative	Negative	Negative	Negative
TTF1	Negative	Negative	Negative	Negative	Negative
CK19	Positive	Positive	Negative	Negative	Negative
CK5/6	Positive, more intense in the squamoid areas	Positive	Negative	Negative	Negative
P63	Positive	Positive	Negative	Negative	Negative
P40	Positive	Positive	Negative	Negative	Negative
D2-40	Peripheral layer of epithelial nests/ islands	Positive	Negative	Negative	Negative
Calponin	Peripheral layer of the epithelial nests/ islands	Positive	Negative	Negative	Negative
SMA	Few cells at the periphery of the epithelial nests/islands	Positive	Negative	Negative	Negative
S100	Negative	Negative	Negative	Positive	Negative
CD10	Peripheral layer of the epithelial nests/islands	Positive	Negative	Negative	Negative
AR	Positive	Positive (focal)	Negative	Negative	Negative
CD34	Negative	Negative	Positive	Negative	Negative
Vimentin	Negative	Positive	Positive	Positive	Negative
Desmin	Negative	Negative	Negative	Negative	Negative
TdT	Negative	Negative	Negative	Negative	Negative
CD1a	Negative	Negative	Negative	Negative	Negative
CD99	Negative	Negative	Negative	Negative	Negative

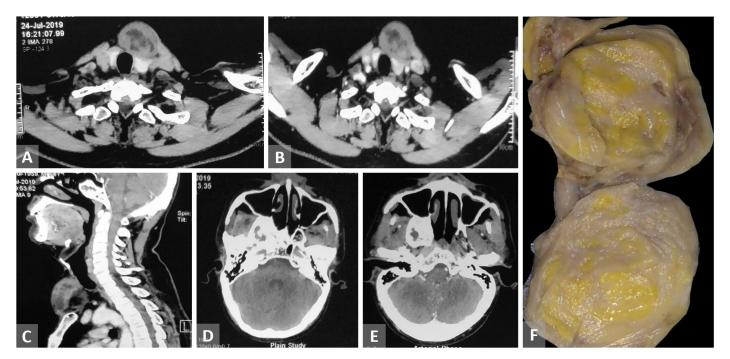

Figure 1. (A-C) Contrast enhanced computed tomography of head and neck and upper part of the chest shows a well-defined rounded minimally enhancing space occupying lesion in the anterior aspect of the neck in left paramedian location. (D and E) CT of head shows an expansile lucent contrast enhancing lesion with thick sclerotic rim in the greater wing of sphenoid extending to pterygoid plate compressing sphenoid sinus. (F) Cut section shows a solid mass with yellow to gray white areas.

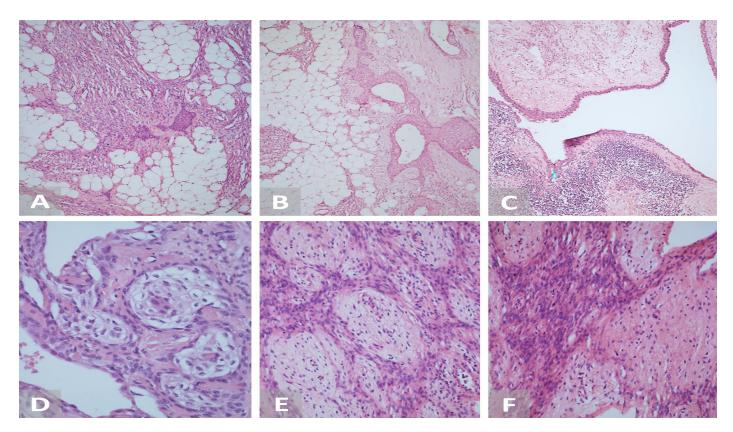

Figure 2. (A) H&E staining under low power microscopy (10x) reveals a tumor showing admixture of spindle cells, adipose tissue, and epithelial cell islands. (B) H&E staining (10x) shows cell nests with central cystic spaces lined by cuboidal epithelial cells. (C) H&E staining (10x) displays cystic spaces lined by glandular epithelial cells showing stratification at places with adjacent lymphoid aggregates. (D) H&E staining under high power microscopy (40x) shows epithelial islands with cytoplasmic clearing and the centrally located cells with increased keratinization. (E and F) H&E staining (10x and 20x) demonstrates plump spindle cells arranged in fascicles and lattice like network surrounded by delicate spindle cells. H&E, hematoxylin and eosin.

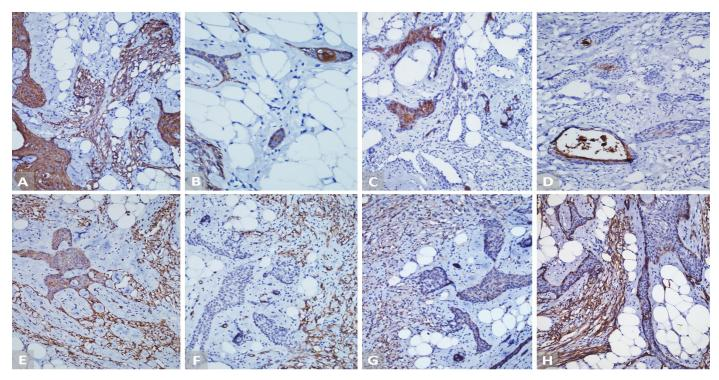

Figure 3. (A) IHC staining (20x) with Pan CK shows positivity in the epithelial islands and spindle cells. (B) IHC staining under high power microscopy (40x) displays intense positivity of CK5/6 in the squamoid areas. (C) IHC staining (20x) with EMA is positive in epithelial cell nests sparing the peripheral layer of cells. (D) IHC staining (20x) with mCEA is positive in the cuboidal cells lining the cysts as well as central cystic spaces within the epithelial islands. (E-H) IHC staining (20x) with Calponin, SMA, CD10, and D2-40 highlights the peripheral layer of epithelial island and plump spindle cells. IHC, immunohistochemistry.

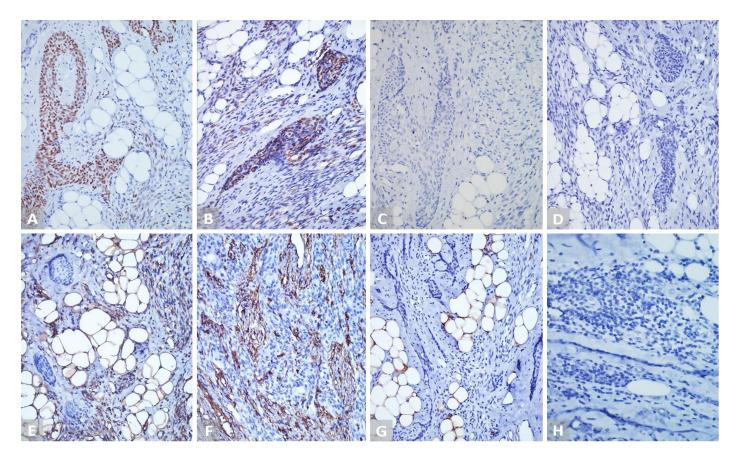

Figure 4. (A and B) IHC staining (20x) with P-40 and p-63 is positive in the epithelial cells and spindle cells. (C and D) IHC staining (20x) with PAX8 and TTF1 is negative in the epithelial cells and spindle cells. (E) IHC staining (20x) with CD34 is positive in delicate spindle cells. (G) IHC staining (20x) with S100 is negative in the spindle cells and epithelial islands. (H) IHC staining (20x) with TdT is negative in the lymphocytes. IHC, immunohistochemistry.

clusters of mature adipocytes. In addition, there was a mild infiltrate of small lymphoid cells forming aggregates. There was no significant pleomorphism or mitotic activity in any of the cellular components. Necrosis was not observed. These microscopic findings were consistent with the diagnosis of what is referred to as "ectopic hamartomatous thymoma."

The details of the immunohistochemical findings of the different constituents of the lesion are summarized in Table 1 and illustrated in Figure 3 and Figure 4. The postoperative course was uneventful, and the patient was discharged. The follow-up examination of the patient showed no evidence of recurrence or metastasis after 6 months of resection.

#### **DISCUSSION**

Ectopic hamartomatous thymoma was first described by Smith and McClure in 1982 [3]. Two years later it was considered as a separate disease by Rosai et al. [4]. There is a lot of controversy in literature regarding the nomenclature and origin of these tumors. The term ectopic hamartomatous thymoma was first introduced by Rosai [4]. These tumors were thought to arise from developmental abnormalities of the third and fourth branchial pouches, the cervical sinus, or the ultimobranchial body [4-7]. We contend that the term ectopic hamartomatous thymoma is a misnomer as this lesion is neither ectopic nor a hamartoma. It is a neoplastic lesion with tumor components indigenous to the site. Though the term thymoma is used in the nomenclature, there is no evidence of thymic origin or differentiation. None of the reported ectopic hamartomatous thymomas have mediastinum or thymus [8]. Since then various nomenclatures have been proposed including "branchial anlage mixed"

tumor" and "thymic anlage tumor." The latest is the term "biphenotypic branchioma" suggested by Sato et al. [1].

The morphological and immunohistochemical findings of the present case are in agreement with previous observations denying thymic origin. As stated previously, the tumor does not affect mediastinum and does not show thymic elements [8]. This tumor also lacks the characteristic lobular architecture of thymoma. The lymphocytic component in this lesion is minor and lacks CD99, TDT and CD1a which characterize thymic lymphocytes. Although Lee et al. favored a thymic origin because of the presence of CD99+ lymphocytes in this lesion [9], other studies including the present one refute this observation [10,11]. The absence of PAX8 staining and presence of myoepithelial component as evidenced by combined positivity for SMA, CD10, calponin, p63, and p40 further emphasize the non-thymic origin of this tumor. Further, in the present case, we demonstrated D2-40 staining in the peripheral layer of epithelial islands and plump spindle cells similar to expression of the other myoepithelial markers. Though D2-40 is a popularly known lymphatic endothelial marker and has been found to be expressed in myoepithelial cells, expression in ectopic hamartomatous thymoma has not been evaluated till date [12].

This case also shows that the epithelial components are in fact epithelial-myoepithelial islands having inner multilayered epithelial cell bound by a single layer of peripheral myoepithelial cells. These central epithelial cells showed predominantly squamous differentiation as evidenced by p40, p63, and CK5/6 positivity. The glandular differentiation of epithelial nests at the centre and cystic spaces was highlighted by CEA. EMA stained only the central epithelial cells sparing the peripheral myoepithelial cells whereas reverse staining pattern was seen with myoepithelial markers calponin, SMA, and D2-40. The morphological and immunophenotyping findings of the present

case also demonstrate that plump spindle cell are myoepithelial in nature and have phenotypic and histogenetic similarity to peripheral layer of epithelial cell nests.

Based on the above morphologic and immunophenotypic features, we stress the need to discontinue the existing term of ectopic hamartomatous thymoma and replacing it with suitable nomenclature that aptly denotes its phenotype and possible histogenesis. We propose a new terminology "Triphasic Epithelial Myoepithelial Mesenchymal Branchial Anlage Tumor (TEMMBAT)" as it encompasses three important constituents of the lesion (epithelial, myoepithelial, and mesenchymal) and its possible histogenesis in relation to branchial remnants.

We further recommend the removal of this entity from current classification under soft tissue tumors of uncertain differentiation. We propose that it should be re-classified under the newly introduced category of "Tumors and tumor-like lesions of the neck and lymph nodes" in WHO classification of Head and Neck tumors as these occur almost exclusively in the neck with rare exceptions [13].

#### **CONCLUSION**

Ectopic hamartomatous thymoma is a rare neoplasm with classic anatomical location and characteristic histological and immunohistochemical features. Awareness of ectopic hamartomatous thymoma is essential to accurately diagnose these lesions which clinically mimics lipoma. Morphological and immunohistochemical findings do not favor a thymic origin and could represent tumor arising from branchial remnants. Hence, we favor re-designating and re-classifying this entity.

#### **ARTICLE INFORMATION**

\*Correspondence: Shantveer G Uppin, MD, Department of Pathology, Nizam's Institute of Medical Sciences, Punjagutta, Hyderabad, Telangana, India. Email: drsguppin@yahoo.co.in

Received: Feb. 05, 2020; Accepted: Mar. 23, 2020; Published: Sep. 09, 2020

**DOI:** 10.24983/scitemed.aohns.2020.00136

**Contributions of Various Authors:** Monalisa Hui contributed to the manuscript preparation, literature search, and data analysis; Shantveer G Uppin contributed to the concept, definition of intellectual content, and manuscript preparation; Tara Roshni Paul, Subhranshu Jena, Rajashekar Santappa Patil, and R Ranganath contributed to review of the manuscript; and all authors approved the final manuscript as submitted.

**Author Declaration:** The requirements for authorship as mentioned above have been met. Each author believes that the manuscript represents honest work.

Ethics Approval and Consent to Participate: The study is in accordance with the

ethical standards of the 1964 Helsinki declaration and its later amendments or comparable ethical standards.

**Funding:** The study did not receive any specific grant from funding agencies in the public, commercial, or not-for-profit sectors.

**Conflict of Interest:** The authors report no financial or other conflict of interest relevant to this article, which is the intellectual property of the authors.

**Copyright** © **2020** The Authors. This is an open-access article distributed under the terms of the Creative Commons Attribution 4.0 International License (CC-BY).

#### **REFERENCES**

- Sato K, Thompson LDR, Miyai K, Kono T, Tsuda H. Ectopic hamartomatous thymoma: A review of the literature with report of new cases and proposal of a new name: Biphenotypic branchioma. *Head Neck Pathol* 2018;12(2):202-209.
- Cui W, Li D, Liu Y, et al. Ectopic hamartomatous thymoma (biphenotypic branchioma): A
  case report and review of the literature. Medicine (Baltimore) 2018;97(28):e11459.
- Smith PS, McClure J. Unusual subcutaneous mixed tumour exhibiting adipose, fibroblastic, and epithelial components. J Clin Pathol 1982;35(10):1074-1077.
- Rosai J, Limas C, Husband EM. Ectopic hamartomatous thymoma. A distinctive benign lesion of lower neck. Am J Surg Pathol 1984;8(7):501-513.
- Fetsch JF, Weiss SW. Ectopic hamartomatous thymoma: Clinicopathologic, immunohistochemical, and histogenetic considerations in four new cases. Hum Pathol 1990;21(6):662-668.
- Fetsch JF, Laskin WB, Michal M, et al. Ectopic hamartomatous thymoma: A clinicopathologic and immunohistochemical analysis of 21 cases with data supporting reclassification as a branchial anlage mixed tumor. *Am J Surg Pathol* 2004;28(10):1360-1370.
- Armour A, Williamson JM. Ectopic cervical hamartomatous thymoma showing extensive myoid differentiation. J Laryngol Otol 1993;107(2):155-158.
- Jing H, Wang J, Wei H, et al. Ectopic hamartomatous thymoma: Report of a case and review of literature. Int J Clin Exp Pathol 2015;8(9):11776-11784.
- Lee SN, Cho MS, Koo H, Han WS. Ectopic hamartomatous thymoma: A case report showing CD99+ lymphocytes and a low proliferation index. Arch Pathol Lab Med 2003;127(9):e378-381.
- Henderson CJ, Gupta L. Ectopic hamartomatous thymoma: A case study and review of the literature. Pathology 2000;32(2):142-146.
- Fukunaga M. Ectopic hamartomatous thymoma: A case report with immunohistochemical and ultrastructural studies. APMIS 2002;110(7-8):565-570.
- Ren S, Abuel-Haija M, Khurana JS, Zhang X. D2-40: An additional marker for myoepithelial cells of breast and the precaution in interpreting tumor lymphovascular invasion. *Int J Clin Exp Pathol* 2011;4(2):175-182.
- Chan JKC. Ectopic hamartomatous thymoma. In: Fletcher CDM, Bridge JA, Hogendoorn PCW, Mertens F, editors. WHO Classification of Tumours of Soft Tissue And Bone. Lyon: IARC Press; 2013. pp. 201-202.