# **CASE REPORT**

# Postoperative Monitoring of Free Flaps Using Smartphone Thermal Imaging May Lead to Ambiguous Results: Three Case Reports



Mario Arturo Moran-Romero, MD1; Francisco Javier López-Mendoza, MD, MBA, FACS2\*

<sup>1</sup> Division of Plastic and Reconstructive Surgery, Hospital General Dr. Manuel Gea Gonzalez, Mexico City, Mexico <sup>2</sup> Department of Plastic and Reconstructive Surgery, Hospital Angeles Pedregal, Mexico City, Mexico

#### **ABSTRACT**

Free tissue transfer is considered to be the gold standard of treatment for complex defects in various parts of the body. The increased use of smartphones and cellular technology in recent years has contributed to a revolutionary era in flap monitoring technology. Smartphone thermal imaging provides a low-cost alternative to traditional flap monitoring techniques. Nevertheless, there are significant concerns about the accuracy and reliability of this technique. In this article, we demonstrate three cases in which smartphone thermal imaging information was misleading. Within this analysis, we describe how clinical decision making should be approached in each of the cases. For a clinician to gain a comprehensive understanding of the limitations and capabilities of smartphone thermal imaging, it is essential to communicate clinically relevant events during the application of the technology.

# INTRODUCTION

For complex defects in various parts of the body, free tissue transfer has become the standard of care in the current era of reconstructive medicine. The success rate for free flap transfers has been reported to be as high as 95% [1]. In cases where the flap becomes compromised postoperatively, immediate intervention might be effective in preserving the flap, provided that it is performed in a prompt and timely manner. Therefore, the postoperative monitoring of the patient is one of the most critical steps in ensuring the success of free flap surgery [3].

The monitoring of flaps may be performed by a variety of techniques, such as superficial Doppler, implantable Doppler, infrared spectroscopy, laser Doppler, indocyanine green, fluorometer, as well as the older methods of tissue pricking, temperature monitoring, and clinical evaluation [4]. Recent advances in smartphone and cellular technologies have led to a breakthrough era of promising techniques for monitoring flaps [5]. There is growing use of smartphone thermal imaging (SPTI) as a tool to detect perforators during the flap planning process and to monitor the flaps postoperatively. With the advent of low-cost devices, real-time thermal imaging is now widely available and should be used in conjunction with existing technologies in order to provide additional clinical information that can be used to facilitate assessment, execution, and postoperative monitoring of each step of the tissue transfer procedure [6].

As a step toward successfully implementing the newly developed flap monitoring technology, it is imperative that users become familiar with the possible clinical outcomes of the device in order to gain a clear understanding of its limitations and capabilities. However, there have been relatively few studies examining flap monitoring techniques from a clinical standpoint. There is a need for further research into clinically and practically relevant parameters, such as flap salvage rate, false positive rate, and cost-effectiveness, in order to allow objective comparisons between monitoring techniques [7]. Nevertheless, we recognize that conducting a randomized clinical trial would be a difficult and costly endeavor due to the fact that a large sample size is needed since the failure rate is expected to be 5%. Meanwhile, flap monitoring is typically performed with a multimodal approach, and the flap monitoring protocol also varies considerably based on the preferences of each surgeon. Taking into account the issues raised above, there may be some concerns regarding the accuracy and reliability of this new technology for monitoring flaps.

Throughout the article, we present three cases of ambiguous observations that occurred during the application of SPTI for the postoperative evaluation of flaps. A false positive result may lead to unnecessary exploration of the flap, which could result in significant morbidity and medical expense. In contrast, false negative results can also contribute to delayed diagnosis, which in turn can result in flap loss. We analyze the phenomenon of ambiguous observations made during the use of SPTI to monitor flaps postoperatively in our discussion section.

### **FLAP MONITORING**

Monitoring of the flap was performed using a FLIR ONE PRO camera (Extech, Nashua, NH, USA) in the first and second cases. In the third case, we monitored the flap using a SEEK Compact camera (SEEK thermal, Santa Barbara, CA, USA). Both the FLIR ONE PRO camera and the SEEK Compact camera produce a digital image which is superimposed with a thermal image. The FLIR ONE PRO camera has a thermal resolution of 160 x 20 and a temperature range of -4 °F to 752 °F [8]. The SEEK Compact camera is equipped with a 206 x 156 thermal sensor that can measure objects at temperatures ranging from -40 F° to 626 °F [9]. We may utilize either camera depending on its availability. A note of caution should be made regarding the fact that neither of the cameras was originally designed for medical applications.

At the end of the surgery, flap monitoring with SPTI was initiated. The flap was monitored every two hours during the first 48 hours following surgery, and then every four hours on the third day. The patients were discharged on the fourth postoperative day, and weekly office visits were arranged. A temperature measurement was conducted approx-

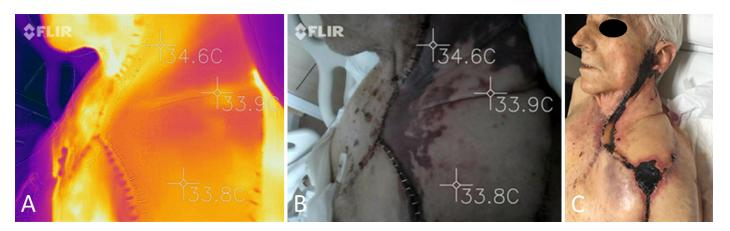

Figure 1. Reconstruction of the neck using a large transverse rectus abdominus myocutaneous flap. (A) An image of the transverse rectus abdominus myocutaneous flap captured with a FLIR ONE PRO camera on the third postoperative day indicates a slight increase in temperature at the flap's perimeter. (B) A clinical image depicting epidermolysis on the periphery of the flap on the fourth postoperative day. (C) Partial flap necrosis observed on the twentieth postoperative day. It can be observed that the final area of necrosis corresponds to the areas which had a temperature change during early follow-up.

imately 30 cm away from the patient's body. Gauze, clothing, and bandages were removed from the patient for a period of 5 minutes before any measurements were taken. A dry gauze was used to clean the flap and adjacent tissues in order to remove any sweat or fluid. A semi-quantitative comparison was conducted by using a color paddle to compare the thermal readings from the flap and adjacent tissues.

# **CASE REPORTS**

#### Case 1

This case report describes the surgical management of an 82-year-old male patient with basal cell carcinoma on the left supraclavicular fossa. The surgical interventions included the wide excision of the basal cell carcinoma, parotidectomy, clavicle excision, modified radical neck dissections, and resection of the clavicular head of the pectoralis major muscle and omohyoid muscle. An extensive surgical defect (40 cm in length by 14 cm in width) was created as a result of the resection of the tumor. Considering the considerable size of the defect, it was determined that a transverse rectus abdominus myocutaneous flap was inadequate to close the wound, particularly in the lateral region. In this immediate reconstruction, a free transverse rectus abdominus myocutaneous flap was performed along with the advancement of a deltopectoral flap. There was a small hematoma which was drained without the need for surgical intervention.

On the third postoperative day, SPTI showed a slight increase in temperature at both the caudal and cephalic edges, zone IV of the flap (Figure 1A). During the fourth postoperative day, the flap displayed a change in color and epidermolysis on its periphery (Figure 1B). As the central portion of the flap displayed normal clinical characteristics and an acceptable temperature according to the SPTI, it was determined that there was no need to re-explore the flap urgently in this case. Nonetheless, a partial flap necrosis was observed on the twentieth postoperative day (Figure 1C). As can be seen in Figure 1, the final area of necrosis corresponds to the areas that experienced a temperature change during the early follow-up period. Necrosis of the wound was treated as an expectant condition. Debridement was completed followed by the re-advancement of the deltopectoral flap and grafting of skin to close the wound.

#### Case 2

This case describes the treatment of a 57-year-old female patient who underwent immediate breast reconstruction using a microvascular breast sharing technique following a skin-sparing mastectomy (Figure 2A). The intraoperative indocyanine green angiogram confirmed that the flap received adequate blood supply (Figure 2B). The flap was based on the lateral thoracic pedicle.

Three days following surgery, the flap began to show mild signs of congestion (Figure 2C). However, the indocyanine green angiography revealed that the flap had normal perfusion. According to the SPTI, the flap was at an appropriate temperature compared to the surrounding skin (Figure 2D). Due to indocyanine green angiography and SPTI, there was a false sense of security created, which prevented an urgent investigation of the flap from being conducted. After a third week of follow-up, the flap developed fat necrosis and was ultimately reabsorbed (Figure 2E).

#### Case 3

A 76-year-old female patient underwent reconstructive surgery to repair a defect on her scalp with a free anterolateral thigh flap. Upon immediate postoperative assessment, the flap exhibited normal capillary filling, normal temperature, and normal color. Nevertheless, the SPTI result indicated a low temperature on the anterolateral thigh flap despite repeated calibration of the device (Figure 3A). As the flap exhibited excellent clinical characteristics (Figure 3B), it was not deemed necessary to re-explore it, and close clinical monitoring was maintained throughout the healing process. The patient was discharged from the hospital on the third postoperative day, and no flap complications were identified during follow-up (Figure 3C).

### DISCUSSION

There are a variety of postoperative monitoring techniques available, all of which have different levels of complexity, invasiveness, and effectiveness. It is of paramount importance that the early detection of vascular compromise be conducted in the postoperative setting. The advent of thermal imaging has allowed non-contact vascular imaging to be performed indirectly without the use of ionizing radiation and intravenous contrast agents [6]. A major advantage of the procedure is its non-inva-

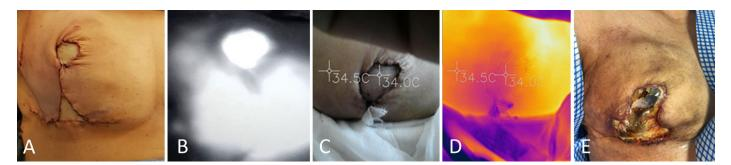

Figure 2. An immediate reconstruction of the breast using a free flap based on the contralateral lateral thoracic artery. (A) An immediate postoperative result after breast reconstruction using the breast sharing technique. (B) An intraoperative indocyanine green angiography showing adequate perfusion of the flap. (C) A clinical photograph of the flap taken three days after surgery shows the appearance of slight congestion. (D) A thermal imaging scan taken three days after surgery shows that the flap is at an appropriate temperature in comparison to the surrounding skin. (E) A third postoperative week examination reveals complete necrosis and dehiscence of the wound in the flap.

siveness as compared to more invasive methods.

As a thermal imaging device, SPTI has been developed to detect perforators during the planning process and to monitor flap status after surgery. The use of SPTI is an effective way to provide postoperative monitoring at a reasonable cost. Nonetheless, there remain concerns regarding the reliability and accuracy of its results for various reasons.

Firstly, the presence of skin temperature interference limits the application of thermographic imaging. In cases where a device has a lower resolution (and is generally less expensive), this factor is particularly influential [10]. There have been some suggestions for measuring the delta of temperature of the flap [11]. Particularly, this approach involves complex calculations, further complicating an already challenging situation. According to our experience, the most useful information can be obtained by comparing the flap temperature with that of the adjacent skin.

On the other hand, the temperature of both the flap as well as its adjacent tissue is affected by the temperature of the room. In contrast to smartphones, professional thermal cameras are more sensitive and thus are less susceptible to being misled by background thermal interference or artifacts [12]. Therefore, it is advisable to consider the effect of ambient temperatures on thermal monitoring of flaps in future experiments and clinical research.

SPTI is also limited by the fact that it relies upon a semi-objective interpretation of the color palette, which represents flap temperature [13]. It is possible that the clinically relevant thresholds and validity for STPI differ between models of the same manufacturer or between manufacturers [14]. Further investigation is needed to establish whether STPI is a reliable and reproducible technique to aid in free flap monitoring.

The first case involves the partial failure of a transverse rectus abdominus myocutaneous flap as a result of congestion in the peripheral part of the flap. In the beginning, SPTI simply displayed a slight increase in temperature along the periphery of the flap (Figure 1A). Following this, clinical signs of venous compromise were noted in the same zone. It is imperative to note that, from a physiological standpoint, early total flap failure is different from partial flap failure. This is because early microvascular compromise is caused by pedicle issues, while partial failure is caused by poor flap design and reverse flow. It was deemed unnecessary to re-explore the flap urgently in this case because the central portion of the flap revealed normal clinical characteristics and an acceptable temperature according to the SPTI.

Free tissue failure is not an all-or-none occurrence. Expectant management may result in acceptable outcomes while avoiding unnecessary iatrogenic complications [15]. The presence of localized thermal changes in a flap does not necessarily justify revision surgery. Instead, such changes should raise questions regarding potential complications. Similar observations have also been documented in animal models [16]. Furthermore, venous obstruction can cause congestion, which may also lead to a transient increase in the temperature of the flap [17]. From our observations in the first case, we are inclined to speculate that the slight rise in temperature was an early sign of venous compromise. Regardless, it would be prudent to verify our observations before making any conclusions.

For the second case, there were no obvious signs of flap failure at the beginning. The venous outflow did not exhibit any early disturbances. The indocyanine green angiography showed that the flap had normal perfusion. There was no evidence that the flap had a significantly lower temperature than the adjacent skin based on the SPTI (Figure 2D). It was impossible to conduct an adequate investigation of the flap within a reasonable timeframe because SPTI and indocyanine green angiography created a false sense of security. Ultimately, the flap suffered a total necrosis within three weeks of the surgery.

The third case is an example of a false positive observation. While the SPTI result indicated a low temperature of the anterolateral thigh flap (Figure 3A), the flap exhibited excellent clinical characteristics (Figure 3B), and therefore re-exploration of the flap was deemed unnecessary. There is a possibility that the false positive observation was caused by the use of Tegaderm® (3M) pads. Furthermore, the surrounding skin was also covered by the pad, but the temperature was appropriate. This exacerbated the false positive observation. As an alternative to re-exploring the flap, an intensive monitoring strategy was implemented. It was fortunate that the flap turned out to be a satisfactory outcome (Figure 3C).

In a prospective study utilizing SPTI, it has been observed that viable flaps are capable of achieving temperatures up to 3°C higher or lower than surrounding tissue without affecting perfusion [18]. There was only one failing flap documented in the study because failing flaps are relatively uncommon in surgery. Another study demonstrated high sensitivity and specificity when using a delta of more than 2°C between the flap and surrounding skin for one measurement, but low predictability [19]. However, the assessment of two positive outcomes within a one-hour period resulted in a sensitivity of 93%, a specificity of 96%, a positive predictive value of 57%, and a negative predictive value of 99%. There remains a degree of uncertainty about the exact range of decreased perfusion that leads to the need for intervention.

One limitation of this study was the heterogeneity of the flaps. The flaps of interest, however, were all free flaps with a skin paddle that al-

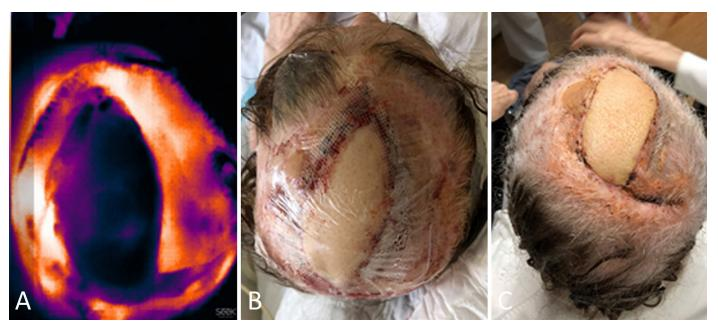

Figure 3. Reconstruction of the scalp with an immediate anterolateral thigh flap. (A) An image of the anterolateral thigh flap taken with a SEEK Compact camera at the end of the surgery indicates a marked decrease in the temperature of the flap. (B) An immediate postoperative photo of the anterolateral thigh flap showing appropriate clinical characteristics. (C) At twenty days postoperatively, the anterolateral thigh flap exhibits excellent clinical characteristics.

lowed surface thermal imaging analysis. An ideal surveillance method should allow different types of free flaps to be monitored. In the case of certain flap types, buried flaps, or intraoral reconstruction, special attention must be paid to surveillance. However, this type of example is not available in the article.

Currently, our practice measures postoperative outcomes based on clinical characteristics and SPTI when doubt arises. In addition, we perform a quantitative analysis for glucose measurements in accordance with Hara et al. [20]. A combination of these approaches could lead to a more accurate evaluation of results.

### CONCLUSION

An indication for re-exploring a flap should be derived from a clinical construct rather than from an isolated observation. Advances in technologies have led to both convenience and complexity in clinical decision-making. Clinicians should be aware that the use of a newly adopted technology can be misleading, especially without objective and standardized parameters.

# **ARTICLE INFORMATION**

\*Correspondence: Francisco Javier López-Mendoza, MD, MBA, FACS, Department of Plastic and Reconstructive Surgery, Hospital Angeles Pedregal, Torre de consultorios, Oficina 605, Camino a Santa Teresa 1055, Col Heroes de Padierna, Mexico City 10700, Mexico. Email: lopezmendozamd@gmail.com

ORCID iDs: Francisco Javier López-Mendoza (https://orcid.org/0000-0001-9065-198X).

Received: Sep. 26, 2021; Accepted: Feb. 07, 2022; Published: Jul. 25, 2022

DOI: 10.24983/scitemed.imj.2022.00163

Disclosure: The manuscript has not been presented at any meetings on the topic.

**Ethics Approval and Consent to Participate:** The study is in accordance with the ethical standards of the 1964 Helsinki declaration and its later amendments or comparable ethical standards. The authors obtained permission from the participants in the human research prior to publishing their images or photographs.

**Funding:** This research has received no specific grant from any funding agency either in the public, commercial, or not-for-profit sectors.

**Conflict of Interest:** There are no conflicts of interest declared by either the authors or the contributors of this article, which is their intellectual property.

**Copyright** © 2022 The Author(s). This is an open-access article distributed under the terms of the Creative Commons Attribution 4.0 International License (CC-BY). In accordance with accepted academic practice, anyone may use, distribute, or reproduce this material, so long as the original author(s), the copyright holder(s), and the original publication of this journal are credited, and this publication is cited as the original. To the extent permitted by these terms and conditions of license, this material may not be compiled, distributed, or reproduced in any manner that is inconsistent with those terms and conditions.

**Publisher Disclaimer:** It should be noted that the opinions and statements expressed in this article are those of the respective author(s) and are not to be regarded as factual statements. These opinions and statements may not represent the views of their affiliated organizations, the publishing house, the editors, or any other reviewers since these are the sole opinion and statement of the author(s). The publisher does not guarantee or endorse any of the statements that are made by the manufacturer of any product discussed in this article, or any statements that are made by the author(s) in relation to the mentioned product.

# REFERENCES

 Nuara MJ, Sauder CL, Alam DS. Prospective analysis of outcomes and complications of 300 consecutive microvascular reconstructions. Arch Facial Plast Surg 2009;11(4):235-239.

- Bui DT, Cordeiro PG, Hu QY, Disa JJ, Pusic A, Mehrara BJ. Free flap reexploration: Indications, treatment, and outcomes in 1193 free flaps. Plast Reconstr Surg 2007;119(7):2092-2100.
- Roehl KR, Mahabir RC. A practical guide to free tissue transfer. Plast Reconstr Surg 2013;132(1):147e-158e.
- Boyko T, Fontenot A, Manisundaram A, Burke M. Current practices in peri-operative free flap anticoagulation and post-operative monitoring of microsurgeons in USA. J Plast Reconstr Aesthet Surg 2019;72(12):2064-2094.
- Suchyta M, Mardini S. Innovations and future directions in head and neck microsurgical reconstruction. Clin Plast Surg 2017;44(2):325-344.
- Hardwicke JT, Osmani O, Skillman JM. Detection of perforators using smartphone thermal imaging. Plast Reconstr Surg 2016;137(1):39-41.
- Kaariainen M, Halme E, Laranne J. Modern postoperative monitoring of free flaps. Curr Opin Otolaryngol Head Neck Surg 2018;26(4):248-253.
- Pro-Grade Thermal Camera for Smartphones: FLIR ONE Pro. Available at: https://www.flir.eu/products/flir-one-pro/ Accessed January 11, 2022.
- Long-range thermal imaging camera for your smartphone: Seek Compact. Available at: https://www.thermal.com/compact-series.html Accessed January 11, 2022.
- Hennessy O, Potter SM. Use of infrared thermography for the assessment of free flap perforators in autologous breast reconstruction: A systematic review. JPRAS Open 2020;23:60-70.
- 11. Perng CK, Ma H, Chiu YJ, Lin PH, Tsai CH. Detection of free flap pedicle thrombosis by infrared surface temperature imaging. J Surg Res 2018;229:169-176.
- 12. Sheena Y, Jennison T, Hardwicke JT, Titley OG. Detection of perforators using

thermal imaging. Plast Reconstr Surg 2013;132(6):1603-1610.

- Hallock GG. Dynamic infrared thermography and smartphone thermal imaging as an adjunct for preoperative, intraoperative, and postoperative perforator free flap monitoring. Plast Aesthet Res 2019;6:29.
- 14. Ko WS, Chiu T. Detection of perforators using smartphone thermal imaging. Plast Reconstr Surg 2016;138(2):380e-381e.
- Weinzweig N, Gonzalez M. Free tissue failure is not an all-or-none phenomenon. Plast Reconstr Surg 1995;96(3):648-660.
- Hummelink S, Kruit AS, van Vlaenderen ARW, Schreinemachers MJM, Steenbergen W, Ulrich DJO. Post-operative monitoring of free flaps using a lowcost thermal camera: A pilot study. European Journal of Plastic Surgery 2020;43(5):589-596.
- Kraemer R, Lorenzen J, Knobloch K, et al. Free flap microcirculatory monitoring correlates to free flap temperature assessment. J Plast Reconstr Aesthet Surg 2011;64(10):1353-1358.
- Meyer A, Roof S, Gray ML, et al. Thermal imaging for microvascular free tissue transfer monitoring: Feasibility study using a low cost, commercially available mobile phone imaging system. Head Neck 2020;42(10):2941-2947.
- Cruz-Segura A, Cruz-Dominguez MP, Jara LJ, et al. Early detection of vascular obstruction in microvascular flaps using a thermographic camera. J Reconstr Microsurg 2019;35(7):541-548.
- Hara H, Mihara M, Iida T, Narushima M, Koshima I. Blood glucose measurement in flap monitoring for salvage of flaps from venous thrombosis. Plast Reconstr Surg 2012;129(3):587e-589e.